# JOURNAL OF CARDIOVASCULAR MAGNETIC RESONANCE<sup>®</sup> Vol. 6, No. 2, pp. 541–548, 2004

VIABILITY

# Influence of Contrast Agent Dose and Image Acquisition Timing on the Quantitative Determination of Nonviable Myocardial Tissue Using Delayed Contrast-Enhanced Magnetic Resonance Imaging

Steffen E. Petersen,<sup>1,3,\*</sup> Oliver K. Mohrs,<sup>2,4</sup> Georg Horstick,<sup>3</sup> Katja Oberholzer,<sup>4</sup> Nico Abegunewardene,<sup>3</sup> Kordula Ruetzel,<sup>3</sup> Joseph B. Selvanayagam,<sup>1</sup> Matthew D. Robson,<sup>1</sup> Stefan Neubauer,<sup>1</sup> Manfred Thelen,<sup>4</sup> Juergen Meyer,<sup>3</sup> and Karl-Friedrich Kreitner<sup>4</sup>

<sup>1</sup>Department of Cardiovascular Medicine, University of Oxford Centre for Clinical Magnetic Resonance Research (OCMR), John Radcliffe Hospital, Oxford, UK <sup>2</sup>Cardiovascular Centre Bethanien (CCB), Frankfurt/Main, Germany <sup>3</sup>2nd Medical Clinic and <sup>4</sup>Department of Radiology, Johannes Gutenberg-University Hospital, Mainz, Germany

# ABSTRACT

Background: Delayed contrast-enhanced magnetic resonance imaging (ceMRI) has been shown to identify areas of irreversible myocardial injury due to infarction (MI) with high spatial resolution, allowing precise quantification of nonviable (hyperenhanced) myocardium. The aim of our study was to investigate the size of nonviable myocardium quantitatively as a function of time post-contrast when inversion time is held constant in patients post-myocardial infarction using two contrast agent (CA) doses. Methods: Nine patients with chronic MI underwent two MR scans on a 1.5 Tesla system. Contrast-enhanced MRI data in two short-axis (SA) slices were continuously acquired until 40 minutes after CA injection [gadolinium diethylenetriamine pentaacetic acid (Gd-DTPA), 0.1 mmol/kg body weight=single dose] interrupted only for a complete stack of SA slices encompassing the entire left ventricle (LV) between minutes 20 and 28. Left ventricular mass showing hyperenhancement was determined. The measurement was repeated on the subsequent day with double dose CA (0.2 mmol/kg body weight). Differences of signal intensities for hyperenhanced, nonhyperenhanced myocardium, and LV cavity were calculated. Results: Total mass of hyperenhancement from a complete SA stack acquired between minutes 20 and 28 was lower for single dose CA [9.0% vs. 14.2% for single and

<sup>\*</sup>Correspondence: Dr. Steffen E. Petersen, Department of Cardiovascular Medicine, John Radcliffe Hospital, Headley Way, Oxford, OX3 9DU, UK; Fax: ++44-1865-222077; E-mail: steffen.petersen@gmx.de.



Petersen et al.

double dose, respectively (p=0.03)]. Ten to 18 minutes after CA injection, there was no significant difference between the two doses and to an internal reference for both single and double dose. For single dose the image contrast between hyperenhancement and LV cavity was superior (minutes 10 to 16, p<0.05) but inferior between hyperenhanced and nonhyperenhanced myocardium (minutes 6 to 16, p<0.05). *Conclusion:* Myocardial infarct size measurements are a function of time postcontrast when inversion time is held constant regardless of the contrast agent dose. These data underscore the fact that a standardized imaging protocol that defines how the appropriate inversion time should be selected is needed for comparison of results obtained at various cMR sites.

*Key Words:* Contrast media; Magnetic resonance imaging; Myocardial infarction; Viability; Delayed enhancement.

# **INTRODUCTION**

Delayed contrast-enhanced magnetic resonance imaging (ceMRI) has been shown to identify areas of irreversible myocardial injury due to infarction (MI) in the acute (Dendale et al., 1998; de Roos et al., 1989; Eichstaedt et al., 1989; Fieno et al., 2000; Judd et al., 1995; Kim et al., 1996, 1999; Kramer et al., 2000; Lima et al., 1995; Oshinski et al., 2001; Saeed et al., 2001; Van Rossum et al., 1990; Wu et al., 1998; Yokota et al., 1995), subacute (Choi et al., 2001; Fieno et al., 2000; Kim et al., 1999; Petersen et al., 2003; Rogers et al., 1999), and chronic phase (Choi et al., 2001; Fedele et al., 1994; Fieno et al., 2000; Kim et al., 1999, 2000; Lauerma et al., 2000; Petersen et al., 2003; Ramani et al., 1998; Rogers et al., 1999; Sandstede et al., 2000a) of MI. The high spatial resolution of the technique allows precise quantification of nonviable myocardium. Two developments have been seminal for this approach: First, in an animal model, Judd et al. (1995) described a close agreement between histological MI size and the MI size determined with ceMRI. Second, Simonetti et al. (2001) showed substantially enhanced image contrast between viable and nonviable myocardium with an inversion-recovery Turbo-FLASH (fast low-angle shot) sequence. The delayed enhancement technique has recently been widely used in animal models (Judd et al., 1995; Kim et al., 1996, 1999; Oshinski et al., 2001; Pereira et al., 1996, 2000a,b; Rehwald et al., 2002) and patients (Choi et al., 2001; Kim et al., 2000; Klein et al., 2002; Sandstede et al., 2000a,b; Wu et al., 1999) to identify irreversibly injured nonviable myocardium and is now considered the reference by many investigators. However, with the widespread use of this MR technique, different imaging protocols have evolved that vary with regard to contrast dose and timing of image acquisition after contrast injection and inversion time settings. Underlying mechanisms and factors influencing ceMRI image contrast remain to be fully defined. Thus, there is a need to optimize and standardize protocols for ceMRI, so that data obtained from different cMR sites are directly comparable.

Therefore, the aim of our study was to investigate the size of nonviable myocardium quantitatively as a function of time post-contrast when inversion time is held constant in patients post-myocardial infarction using two contrast agent (CA) doses.

#### **METHODS**

#### **Patient Group**

Patients with a history of chronic (older than 8 weeks) anterior myocardial infarction and typical electrocardiogram (ECG) changes were included  $[n=9, all male, age 54.3\pm9.8 (mean\pm SD)]$  in the study. None of the patients had a contraindication to MRI, and all gave written informed consent to the study protocol, which had been approved by the local ethics committee.

#### **Study Protocol**

Two MR scans (Fig. 1) were performed on consecutive days on a 1.5 Tesla MR system (Sonata Siemens Medical Solutions, Erlangen, Germany). On day 1, Cine TrueFISP sequences were performed to identify the area of myocardial infarction via altered regional wall motion [repetition time/echo time (TR/TE) 34.8/1.6 ms, field of view (FoV)  $340 \times 340$  mm<sup>2</sup>, matrix  $183 \times 256$ , slice thickness 7 mm, slice distance 10 mm, temporal resolution 35 ms]. Vertical (VLA) and horizontal (HLA) long-axis and short-axis (SA) cines encompassing the entire left ventricle were acquired. To follow image contrast changes over time, two SA slices with altered regional wall motion were chosen for ceMRI. These were then acquired in an





#### Determination of Nonviable Myocardial Tissue Using ceMRI

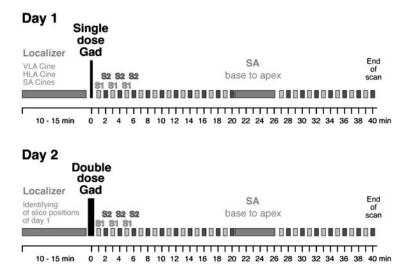

Figure 1. Study protocol (Gad=Gadolinium-DTPA, VLA=vertical long axis, HLA=horizontal long axis, SA=short axis, S1 = slice 1, S2 = slice 2).

alternating order every other minute (i.e., slice 1 at minute 1, 3, 5, etc. and slice 2 at minute 2, 4, 6, etc.) until 40 minutes after contrast agent injection [Gadolinium-DTPA (Gd-DTPA), 0.1 mmol/kg body weight= single dose, segmented inversion-recovery Turbo-FLASH, TR/TE 750/4.4 ms, constant TI of 260 ms, slice thickness 6 mm, slice distance 10 mm, FoV  $276 \times 340$  mm<sup>2</sup>, matrix  $166 \times 256$ ]. To quantify the total mass of nonviable myocardium, between minutes 20 and 28, VLA, HLA, and SA ceMRI images encompassing the entire left ventricle were acquired.

To determine the influence of contrast agent dose, the protocol was repeated on day 2 with double dose contrast agent (0.2 mmol Gd-DTPA/kg body weight), using the identical imaging planes and acquisition protocol (Fig. 2).

#### **MRI Data Analysis**

Planimetric quantification of the areas of hyperenhancement was performed using Adobe<sup>(R)</sup> Photoshop 5.0; results were expressed as percentage of the

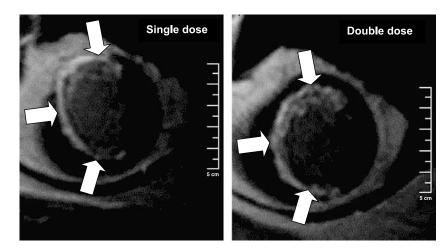

Figure 2. Agreement between areas of hyperenhancement in single dose (left panel) and double dose (right panel) short-axis slices in the same patient. White arrows pointing to hyperenhancement in the anterior, septal, and inferior myocardium. Left panel acquired with single dose (0.1 mmol/kg Gd-DTPA, 8 minutes after contrast agent administration), right panel with double dose contrast agent (0.2 mmol/kg Gd-DTPA, 24 minutes after contrast agent administration) using an ECG-triggered segmented inversion-recovery turboFLASH sequence in breath-holding with an inversion time held constant (TI 260 ms).





Petersen et al.

left ventricular mass in that slice. The mass of hyperenhancement in two short-axis slices was studied over time for both contrast agent doses, and the total mass of hyperenhancement (complete short axis stack) was calculated for both doses between minute 20 and 28.

The signal intensities in hyperenhanced and nonhyperenhanced myocardium as well as in the left ventricular cavity were measured over the time course with the Siemens software Mean Curve (part of the MR Syngo 2002B, Siemens Medical Solutions, Erlangen, Germany). Contrast of delayed enhancement images was evaluated by the difference of signal intensities between hyperenhanced myocardium and nonhyperenhanced myocardium and between hyperenhanced myocardium and left ventricular cavity. A higher absolute value is a marker for superior delineation regardless of positive or negative values.

### **Statistical Analysis**

Total mass of hyperenhancement and image contrast parameters were tested for differences between single and double dose contrast agent using the Wilcoxon's signed rank test as this test does not rely on the assumption of a Gaussian distribution of the data (Kusuoka and Hoffman, 2002). The same test was applied for each acquisition time point in the time course study to analyze differences of mass of hyperenhancement to the internal reference double dose contrast agent at 20 minutes and between both contrast agent doses. The internal reference was defined in absence of a histological gold standard (e.g., triphenyltetrazolium chloride staining) and based on the protocols used by Kim et al. (2000), this being a standard that has been comprehensively validated. The level of significance was p<0.05. Values are given as mean±standard error of the estimate (SEE) unless stated otherwise.

#### RESULTS

# Total Hyperenhanced Left Ventricular Mass

All nine patients showed an area of hyperenhancement in the anterior myocardium and an associated regional wall motion abnormality in this area.

Total mass of hyperenhancement was significantly lower for the single dose group for the short-axis stack of images acquired between 20 and 28 minutes [Fig. 3;

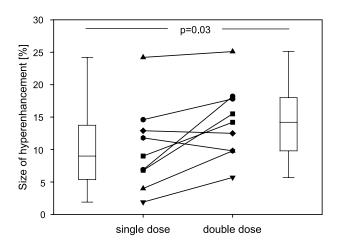

*Figure 3.* Size of hyperenhancement [%] between minutes 20 and 28.

9.0% vs. 14.2% for single and double dose, respectively (p=0.03)].

#### **Time Course of Delayed Enhancement**

Extent of Delayed Enhancement

After the administration of contrast agent, over the first 10 minutes a sharp increase of the area of hyperenhancement was observed for both doses (Fig. 4). After this upslope, the curves reached a plateau phase. Thirty minutes post contrast agent administration the extent of hyperenhancement decreased rapidly for single dose, whereas for double dose it remained constantly elevated. Between 4 and 18 minutes post Gd-DTPA injection there was no significant difference between single and double dose (p>0.05). No significant difference between mass of hyperenhancement and the internal reference (mass of hyperenhancement at 20 minutes with double dose contrast agent) was seen between 6 and 20 minutes for single dose and between 10 and 40 minutes for double dose. Overall, between 10 and 18 minutes post Gd-DTPA administration there was no significant difference between the two dose groups nor did they differ significantly from the internal reference. The percentage difference between the extent of hyperenhancement to the internal reference [Change (%)=100\*mass of hyperenhancement/internal reference] for single dose was highest for minute 2 (-74.9%) and lowest for minute 18 (1.3%). For double dose the maximal difference was -93.9%at minute 2 and 0% at minute 20 (internal reference). Mean differences for the period 10 to 18 minutes post



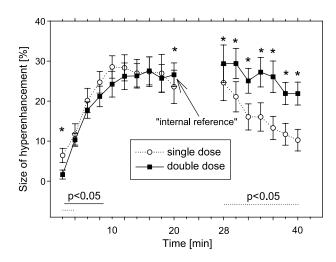

Determination of Nonviable Myocardial Tissue Using ceMRI

*Figure 4.* Time course of size of hyperenhancement (%) (slices 1 and 2) (\* denotes statistical significance p < 0.05 between single and double dose contrast agent; significance between each dataset and the internal reference double dose at minute 20 is shown as a dotted line for single dose and as a solid line for double dose contrast agent).

Gd-DTPA injection were 3.9% and -2.2% for single and double dose, respectively.

#### Image Contrast

The delayed enhancement contrast between hyperenhanced, nonhyperenhanced myocardium, and the left

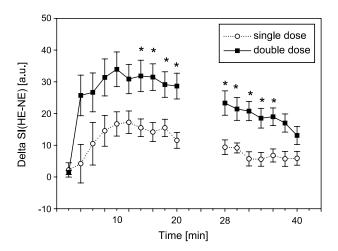

*Figure 5.* Time course of contrast between hyperenhanced and nonenhanced myocardium [\* denotes statistical significance p < 0.05 between single and double dose contrast agent; Delta SI(HE – NE)=difference of signal intensities between hyperenhanced and nonenhanced myocardium].

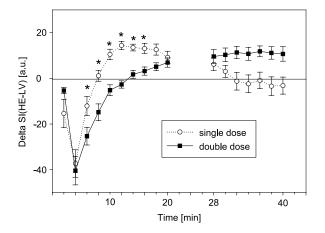

*Figure 6.* Time course of contrast between hyperenhanced myocardium and left ventricular cavity [\* denotes statistical significance p < 0.05 between single and double dose contrast agent; Delta SI(HE-LV)=difference of signal intensities between hyperenhanced myocardium and left ventricular cavity].

ventricular cavity also changed over time (Figs. 5 and 6).

The contrast between hyperenhanced and nonhyperenhanced myocardium (Fig. 5) was significantly higher for double dose for each time point between 14 and 36 minutes compared to single dose (p<0.05).

The time course of image contrast between hyperenhanced myocardium and the left ventricular cavity for the two contrast agent doses showed a significant difference for each time point between 6 and 16 minutes (p<0.05, Fig. 6). Negative values in the early phase of contrast agent distribution represented higher signal in the left ventricular cavity. Positive values at a late image acquisition time were due to the hyperenhanced regions showing higher signal intensity than the left ventricular cavity. Conversely, this contrast inversion was reached earlier for single dose (minute 8) compared to double dose contrast agent (minute 14 post administration of contrast agent). The absolute value of this image contrast parameter was higher for single dose between minutes 10 to 16 and higher for double dose between minutes 6 to 8.

# DISCUSSION

Our study demonstrates, for the first time in humans, that quantification of infarct size by ceMRI is influenced by both contrast agent dose and timing of image acquisition when the TI is kept constant. Copyright © Marcel Dekker, Inc. All rights reserved







#### Petersen et al.

Between 10 and 18 minutes after contrast agent injection, there was no significant difference for infarct size between the two contrast agent doses and to the defined internal reference double dose at 20 minutes. The image contrast for single dose, however, was superior between hyperenhanced myocardium and the left ventricular cavity but inferior between hyperenhanced and nonhyperenhanced myocardium. Importantly, for both contrast agent doses, the contrast for distinction between hyperenhanced and nonhyperenhanced myocardium was sufficient for easy delineation.

The underlying mechanisms of delayed enhancement in areas of irreversibly nonviable myocardial tissue remain to be fully understood. This phenomenon is believed to be due to a change of distribution volumes in favor of extracellular space in acute, subacute, and chronic infarction (Mahrholdt et al., 2002). In the acute and subacute phase this may be due to ruptured cell membranes and edema. Scar tissue, in contrast, is characterized by an increased extracellular space with an excess of collagen matrix.

Gd-DTPA is not a necrosis-specific contrast agent such as porphyrin-based contrast media (Saeed et al., 1999), and it is important to define the factors that influence the quantification of nonviable myocardial tissue by the Gd-DTPA late enhancement technique. Currently, little information is available with regard to this, mainly from animal studies. For example, Oshinski et al. (2001) have demonstrated the critical role of image acquisition timing after Gd-DTPA injection in a rat model of acute MI with variable durations of ischemia and reperfusion. To define the influence of contrast agent dose and image acquisition timing we investigated a study population with chronic myocardial infarction after scar tissue formation in order to avoid underlying changes in delayed enhancement that may occur over time in the acute and subacute phases following myocardial infarction.

The shape of the time curves for mass of hyperenhancement for both contrast agent doses reported here differs from the results of Oshinski et al. (2001): They demonstrated a steady decrease of ceMRI mass of hyperenhancement over time, which lead to overestimation of true infarct size in measurements made too early and an underestimation in very late image acquisition. In contrast, our results, obtained in humans, suggest an underestimation of infarct size in images either acquired too early or too late when inversion time is held constant.

# Limitations of the Study

The study was designed to analyze the dependent variable mass of hyperenhancement and image contrast

over a time period of 40 minutes with the independent variable contrast agent dose. To avoid confounding of the dependent variables by changing TI values, we used a constant TI of 260 ms for all patients and both contrast agent doses, despite the drawback that the signal intensity of viable myocardium was not perfectly nulled in some instances. This study design, therefore, cannot answer the effects of changing TI values on the dependent variables mass of hyperenhancement and image contrast. Lower contrast agent concentration (i.e., single dose and later image acquisition) and consequently higher T1 values necessitate a longer TI for optimal image contrast (Mahrholdt et al., 2002; Simonetti et al., 2001). Future studies should aim to investigate the influence of variable TI and acquisition timing on quantitative MI size determination using delayed enhancement. A study design could now be performed with the recent advent of breath-hold sequences that use varying TI values to identify the optimal TI. The data presented in this manuscript should be interpreted bearing in mind that individually optimizing the TI improves image contrast and could minimize differences of mass of hyperenhancement. Using a nonoptimal TI could lead to an underestimation of infarction due to two reasons: firstly, mistakenly nulling edges of the myocardial infarctions that may have differing T1 values than the core of the infarction and secondly, poor image contrast that does not allow the clear demarcation of areas with high signal intensities. From a practical point of view, optimizing the TI manually needs time (and was thus not feasible in our study design) and experience, because contrast dose, timing of acquisition, trigger pulse settings, and heart rate [i.e., time for the signal to recover after the inversion pulse according to the Bloch equation  $S=S0^*(1-2e^{-t/T1})$ ] need to be taken into account. This tedious adjustment may become dispensable with recently described phase-sensitive reconstruction methods (Kellman et al., 2002).

Unlike in animal experiments, the areas of hyperenhancement in our study of patients with chronic MI could not be compared to a histological "gold standard" of myocardial nonviable tissue (e.g., triphenyltetrazolium chloride staining). Instead, delayed enhancement image acquisition at 20 minutes after contrast agent administration was used as an internal reference in our study based on the original method described by Kim et al. (2000).

# CONCLUSION

Myocardial infarct size measurements are a function of time post contrast when inversion time is





### Determination of Nonviable Myocardial Tissue Using ceMRI

held constant regardless of contrast agent dose. These data underscore the fact that a standardized imaging protocol that defines how the appropriate inversion time should be selected is needed for comparison of results obtained at various cMR sites.

# ACKNOWLEDGMENTS

The authors thank Dr. F. Wiesmann for very helpful discussions. This article contains data from the doctoral thesis of Kordula Ruetzel.

# REFERENCES

- Choi, K. M., Kim, R. J., Gubernikoff, G., Vargas, J. D., Parker, M., Judd, R. M. (2001). Transmural extent of acute myocardial infarction predicts long-term improvement in contractile function. *Circulation* 104:1101–1107.
- Dendale, P., Franken, P. R., Block, P., Pratikakis, Y., De Roos, A. (1998). Contrast enhanced and functional magnetic resonance imaging for the detection of viable myocardium after infarction. *Am. Heart J.* 135:875–880.
- de Roos, A., van Rossum, A. C., van der Wall, E., Postema, S., Doornbos, J., Matheijssen, N., van Dijkman, P. R., Visser, F. C., van Voorthuisen, A. E. (1989). Reperfused and nonreperfused myocardial infarction: diagnostic potential of Gd-DTPA-enhanced MR imaging. *Radiology* 172: 717–720.
- Eichstaedt, H. W., Felix, R., Danne, O., Dougherty, F. C., Schmutzler, H. (1989). Imaging of acute myocardial infarction by magnetic resonance tomography (MRT) using the paramagnetic relaxation substance gadolinium-DTPA. *Cardiovasc. Drugs Ther.* 3:779–788.
- Fedele, F., Montesano, T., Ferro-Luzzi, M., Di Cesare, E., Di Renzi, P., Scopinaro, F., Agati, L., Penco, M., Serri, F., Vitarelli, A., Dagianti, A. (1994).
  Identification of viable myocardium in patients with chronic coronary artery disease and left ventricular dysfunction: role of magnetic resonance imaging. *Am. Heart J.* 128:484–489.
- Fieno, D. S., Kim, R. J., Chen, E. L., Lomasney, J. W., Klocke, F. J., Judd, R. M. (2000). Contrastenhanced magnetic resonance imaging of myocardium at risk: distinction between reversible and irreversible injury throughout infarct healing [in process citation]. J. Am. Coll. Cardiol. 36:1985– 1991.
- Judd, R. M., Lugo-Olivieri, C. H., Arai, M., Kondo, T.,

Croisille, P., Lima, J. A., Mohan, V., Becker, L. C., Zerhouni, E. A. (1995). Physiological basis of myocardial contrast enhancement in fast magnetic resonance images of 2-day-old reperfused canine infarcts. *Circulation* 92:1902–1910.

547

- Kellman, P., Arai, A. E., McVeigh, E. R., Aletras, A. H. (2002). Phase-sensitive inversion recovery for detecting myocardial infarction using gadolinium-delayed hyperenhancement. *Magn. Reson. Med.* 47:372–383.
- Kim, R. J., Chen, E. L., Lima, J. A., Judd, R. M. (1996). Myocardial Gd-DTPA kinetics determine MRI contrast enhancement and reflect the extent and severity of myocardial injury after acute reperfused infarction. *Circulation* 94:3318–3326.
- Kim, R. J., Fieno, D. S., Parrish, T. B., Harris, K., Chen, E. L., Simonetti, O., Bundy, J., Finn, J. P., Klocke, F. J., Judd, R. M. (1999). Relationship of MRI delayed contrast enhancement to irreversible injury, infarct age, and contractile function. *Circulation* 100:1992–2002.
- Kim, R. J., Wu, E., Rafael, A., Chen, E. L., Parker, M. A., Simonetti, O., Klocke, F. J., Bonow, R. O., Judd, R. M. (2000). The use of contrast-enhanced magnetic resonance imaging to identify reversible myocardial dysfunction. *N. Engl. J. Med.* 343: 1445–1453.
- Klein, C., Nekolla, S. G., Bengel, F. M., Momose, M., Sammer, A., Haas, F., Schnackenburg, B., Delius, W., Mudra, H., Wolfram, D., Schwaiger, M. (2002). Assessment of myocardial viability with contrast-enhanced magnetic resonance imaging: comparison with positron emission tomography. *Circulation* 105:162–167.
- Kramer, C. M., Rogers, W. J. Jr., Mankad, S., Theobald, T. M., Pakstis, D. L., Hu, Y. L. (2000). Contractile reserve and contrast uptake pattern by magnetic resonance imaging and functional recovery after reperfused myocardial infarction [in process citation]. J. Am. Coll. Cardiol. 36:1835–1840.
- Kusuoka, H., Hoffman, J. I. (2002). Advice on statistical analysis for circulation research. *Circ. Res.* 91: 662–671.
- Lauerma, K., Niemi, P., Hanninen, H., Janatuinen, T., Voipio-Pulkki, L. M., Knuuti, J., Toivonen, L., Makela, T., Makijarvi, M. A., Aronen, H. J. (2000). Multimodality MR imaging assessment of myocardial viability: combination of first-pass and late contrast enhancement to wall motion dynamics and comparison with FDG PET-initial experience [in process citation]. *Radiology* 217:729–736.
- Lima, J. A., Judd, R. M., Bazille, A., Schulman, S. P., Atalar, E., Zerhouni, E. A. (1995). Regional heterogeneity of human myocardial infarcts





demonstrated by contrast-enhanced MRI. Potential mechanisms. *Circulation* 92:1117–1125.

- Mahrholdt, H., Wagner, A., Judd, R. M., Sechtem, U. (2002). Assessment of myocardial viability by cardiovascular magnetic resonance imaging. *Eur. Heart J.* 23:602–619.
- Oshinski, J. N., Yang, Z., Jones, J. R., Mata, J. F., French, B. A. (2001). Imaging time after Gd-DTPA injection is critical in using delayed enhancement to determine infarct size accurately with magnetic resonance imaging. *Circulation* 104:2838–2842.
- Pereira, R. S., Prato, F. S., Wisenberg, G., Sykes, J. (1996). The determination of myocardial viability using Gd-DTPA in a canine model of acute myocardial ischemia and reperfusion. *Magn. Reson. Med.* 36:684–693.
- Pereira, R. S., Wisenberg, G., Prato, F. S., Yvorchuk, K. (2000a). Clinical assessment of myocardial viability using MRI during a constant infusion of Gd-DTPA. *Magma* 11:104–113.
- Pereira, R. S., Prato, F. S., Lekx, K. S., Sykes, J., Wisenberg, G. (2000b). Contrast-enhanced MRI for the assessment of myocardial viability after permanent coronary artery occlusion. *Magn. Reson. Med.* 44:309–316.
- Petersen, S. E., Voigtländer, T., Kreitner, K.-F., Horstick, G., Ziegler, S., Wittlinger, T., Abegunewardene, N., Schmitt, M., Schreiber, W. G., Kalden, P., Mohrs, O. K., Lippold, R., Thelen, M., Meyer, J. (2003). Late improvement of regional wall motion after the subacute phase of myocardial infarction treated by acute PTCA in a 6-month follow-up. J. Cardiovasc. Magn. Reson. 5:487–495.
- Ramani, K., Judd, R. M., Holly, T. A., Parrish, T. B., Rigolin, V. H., Parker, M. A., Callahan, C., Fitzgerald, S. W., Bonow, R. O., Klocke, F. J. (1998). Contrast magnetic resonance imaging in the assessment of myocardial viability in patients with stable coronary artery disease and left ventricular dysfunction. *Circulation* 98:2687–2694.
- Rehwald, W. G., Fieno, D. S., Chen, E. L., Kim, R. J., Judd, R. M. (2002). Myocardial magnetic resonance imaging contrast agent concentrations after reversible and irreversible ischemic injury. *Circulation* 105:224–229.
- Rogers, W. J. Jr., Kramer, C. M., Geskin, G., Hu, Y. L., Theobald, T. M., Vido, D. A., Petruolo, S., Reichek, N. (1999). Early contrast-enhanced MRI predicts late functional recovery after reperfused myocardial infarction [see comments]. *Circulation* 99:744–750.

- Saeed, M., Bremerich, J., Wendland, M. F., Wyttenbach, R., Weinmann, H. J., Higgins, C. B. (1999). Reperfused myocardial infarction as seen with use of necrosis-specific versus standard extracellular MR contrast media in rats. *Radiology* 213:247– 257.
- Saeed, M., Lund, G., Wendland, M. F., Bremerich, J., Weinmann, H., Higgins, C. B. (2001). Magnetic resonance characterization of the peri-infarction zone of reperfused myocardial infarction with necrosis-specific and extracellular nonspecific contrast media. *Circulation* 103:871–876.
- Sandstede, J. J., Lipke, C., Beer, M., Harre, K., Pabst, T., Kenn, W., Neubauer, S., Hahn, D. (2000a). Analysis of first-pass and delayed contrastenhancement patterns of dysfunctional myocardium on MR imaging: use in the prediction of myocardial viability [see comments]. Am. J. Roentgenol. 174:1737–1740.
- Sandstede, J., Lipke, C., Beer, M., Kenn, W., Pabst, T., Neubauer, S., Hahn, D. (2000b). Evaluating signal intensity of movement-impaired myocardial segments in MR delayed images after administration of Gd-DTPA. Correlation of regional increase in contraction after revascularization. *Radiologe* 40:150–154.
- Simonetti, O. P., Kim, R. J., Fieno, D. S., Hillenbrand, H. B., Wu, E., Bundy, J. M., Finn, J. P., Judd, R. M. (2001). An improved MR imaging technique for the visualization of myocardial infarction. *Radiology* 218:215–223.
- Van Rossum, A. C., Visser, F. C., Van Eenige, M. J., Sprenger, M., Valk, J., Verheugt, F. W., Roos, J. P. (1990). Value of gadolinium-diethylene-triamine pentaacetic acid dynamics in magnetic resonance imaging of acute myocardial infarction with occluded and reperfused coronary arteries after thrombolysis. *Am. J. Cardiol.* 65:845–851.
- Wu, K. C., Rochitte, C. E., Lima, J. A. (1999). Magnetic resonance imaging in acute myocardial infarction. *Curr. Opin. Cardiol.* 14:480–484.
- Wu, K. C., Zerhouni, E. A., Judd, R. M., Lugo-Olivieri, C. H., Barouch, L. A., Schulman, S. P., Blumenthal, R. S., Lima, J. A. (1998). Prognostic significance of microvascular obstruction by magnetic resonance imaging in patients with acute myocardial infarction. *Circulation* 97:765–772.
- Yokota, C., Nonogi, H., Miyazaki, S., Goto, Y., Maeno, M., Daikoku, S., Itoh, A., Haze, K., Yamada, N. (1995). Gadolinium-enhanced magnetic resonance imaging in acute myocardial infarction. *Am. J. Cardiol.* 75:577–581.



# **Request Permission or Order Reprints Instantly!**

Interested in copying and sharing this article? In most cases, U.S. Copyright Law requires that you get permission from the article's rightsholder before using copyrighted content.

All information and materials found in this article, including but not limited to text, trademarks, patents, logos, graphics and images (the "Materials"), are the copyrighted works and other forms of intellectual property of Marcel Dekker, Inc., or its licensors. All rights not expressly granted are reserved.

Get permission to lawfully reproduce and distribute the Materials or order reprints quickly and painlessly. Simply click on the "Request Permission/ Order Reprints" link below and follow the instructions. Visit the <u>U.S. Copyright Office</u> for information on Fair Use limitations of U.S. copyright law. Please refer to The Association of American Publishers' (AAP) website for guidelines on <u>Fair Use in the Classroom</u>.

The Materials are for your personal use only and cannot be reformatted, reposted, resold or distributed by electronic means or otherwise without permission from Marcel Dekker, Inc. Marcel Dekker, Inc. grants you the limited right to display the Materials only on your personal computer or personal wireless device, and to copy and download single copies of such Materials provided that any copyright, trademark or other notice appearing on such Materials is also retained by, displayed, copied or downloaded as part of the Materials and is not removed or obscured, and provided you do not edit, modify, alter or enhance the Materials. Please refer to our <u>Website</u> User Agreement for more details.

# **Request Permission/Order Reprints**

Reprints of this article can also be ordered at http://www.dekker.com/servlet/product/DOI/101081JCMR120030581